Western Trauma Association Critical Decisions in Trauma: Screening for and Treatment of Blunt Cerebrovascular Injuries

Walter L. Biffl, MD, C. Clay Cothren, MD, Ernest E. Moore, MD, Rosemary Kozar, MD, Christine Cocanour, MD, James W. Davis, MD, Robert C. McIntyre, Jr., MD, Michael A. West, MD, PhD, and Frederick A. Moore, MD

Key Words: Blunt trauma, Carotid artery injury, Vertebral artery injury, Carotid dissection, Vertebral dissection, Computed tomographic angiography, Arteriography, Heparin, Antiplatelet therapy, Stroke, Stent, Blunt cerebrovascular injury.

(J Trauma. 2009;67: 1150-1153)

This is a recommended management algorithm from the Western Trauma Association addressing the diagnostic evaluation and management of blunt cerebrovascular injuries (BCVI) in adult patients. Because there are no published prospective randomized clinical trials that have generated class I data, the recommendations herein are based on published observational studies and expert opinion of Western Trauma Association members. The algorithm (Fig. 1) and accompanying comments represent a safe and sensible approach that could be followed at most trauma centers. We recognize that there will be patient, personnel, institutional, and situational factors that may warrant or require deviation from the recommended algorithm. We encourage institutions to use this guideline to formulate their own local protocols.

- From the Department of Surgery (W.L.B., C.C.C., E.E.M.), Denver Health Medical Center, Denver, Colorado; Department of Surgery (R.K.), University of Texas Health Science Center at Houston, Houston, Texas; Department of Surgery (C.C.), University of California Davis Sacramento, California; Department of Surgery (J.W.D.), UCSF/Fresno, Fresno, California; Department of Surgery (R.C.M.), University of Colorado Health Sciences Center, Denver, Colorado; Department of Surgery (M.W.), San Francisco General Hospital, San Francisco, California; and Department of Surgery (F.A.M.), The Methodist Hospital, Houston, Texas.
- The Western Trauma Association (WTA) develops algorithms to provide guidance and recommendations for particular practice areas, but does not establish the standard of care. The WTA develops algorithms based on the evidence available in the literature and the expert opinion of the task force in the recent timeframe of the publication. The WTA considers use of the algorithm to be voluntary. The ultimate determination regarding its application is to be made by the treating physician and health care professionals with full consideration of the individual patient's clinical status as well as available institutional resources and is not intended to take the place of health care providers' judgment in diagnosing and treating particular patients.

Presented at the 39th Annual Scientific Meeting of the Western Trauma Association, February 22–28, 2009, Crested Butte, Colorado.

Address for reprints: Walter L. Biffl, MD, Department of Surgery, MC 0206, 777 Bannock Street, Denver, CO 80204-4507; email: walter.biffl@dhha.org.

DOI: 10.1097/TA.0b013e3181c1c1d6

1150

The Journal of TRAUMA® Injury, Infection, and Critical Care • Volume 67, Number 6, December 2009

The algorithm contains letters at decision points; the corresponding paragraphs in the text elaborate on the thought process and cite the pertinent literature. The annotated algorithm is intended to (a) serve as a quick bedside reference for clinicians; (b) foster more detailed patient care protocols that will allow for prospective data collection and analysis to identify best practices; and (c) generate research projects to answer specific questions concerning decision making in the management of adults with BCVI.

HISTORICAL PERSPECTIVE

Blunt carotid injury (BCI) and blunt vertebral injury, collectively known as BCVI, have historically been considered rare, but potentially devastating, events. Early multicenter reviews collectively reported BCI-related mortality rates of 23%, with 48% of survivors suffering permanent severe neurologic sequelae.^{1–4} In these reviews, the collective incidence of BCI was noted to be 0.1% among blunt trauma victims admitted to trauma centers. In the latter part of the 1990s, with awareness heightened by the landmark series from Memphis,⁵ the reported incidence of BCI increased to 0.24%–0.4%.^{5–7} The Denver group confirmed that many injuries were clinically occult⁸ and instituted liberal screening of asymptomatic patients in the mid-1990s.⁹ Screening for BCVI has now become widespread, and several centers have reported an incidence of BCVI exceeding 1% of blunt trauma admissions.^{10–15}

ANNOTATED TEXT FOR ALGORITHM

- A. Trauma patients with any of the following signs or symptoms should be considered to have BCVI until proven otherwise: arterial hemorrhage from neck, mouth, nose, ears; large or expanding cervical hematoma; cervical bruit in a patient younger than 50 years; focal or lateralizing neurologic deficit, including hemiparesis, transient ischemic attack, Horner's syndrome, oculosympathetic paresis, or vertebrobasilar insufficiency; evidence of cerebral infarction on computed tomography (CT) or magnetic resonance imaging (MRI) scan; or neurologic deficit that is incongruous with CT or MRI findings. Any of these findings should prompt emergent diagnostic evaluation and interventions directed at hemorrhage control or stroke management.
- B. Although it has been suggested that screening of asymptomatic patients is futile,^{16–18} there is evidence that stroke rates are significantly lower in treated patients when

Submitted for publication February 17, 2009.

Accepted for publication September 17, 2009.

Copyright © 2009 by Lippincott Williams & Wilkins

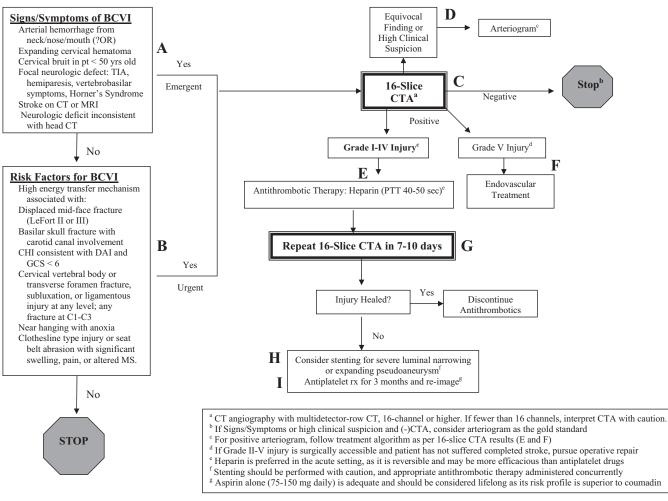

Diagnosis and Management of Blunt Cerebrovascular Injuries

Figure 1. Algorithm for the diagnosis and management of blunt cerebrovascular injuries in adults.

compared with untreated patients.^{11,12,19} Moreover, the Denver group has demonstrated that screening and treatment of BCVI is cost effective.20 Identification of a high-risk group for screening has been debated in the literature. The fundamental mechanisms of internal carotid artery injury include (a) cervical hyperextension or hyperflexion with rotation, stretching the internal carotid artery over the lateral articular processes of cervical vertebral bodies C1-C3; (b) direct cervical trauma; (c) intraoral trauma; and (d) basilar skull fracture involving the carotid canal.^{21,22} The vertebral artery is most commonly injured from C-spine injuries, especially subluxations and fractures of the foramen transversarium.²³ Analyses of screening have identified the following list of high-risk factors for BCVI:9 (a) an injury mechanism compatible with severe cervical hyperextension with rotation or hyperflexion; (b) Lefort II or III midface fractures; (c) basilar skull fracture involving the carotid canal; (d) closed head injury consistent with diffuse axonal injury with Glasgow Coma Scale score <6; (e) cervical vertebral body or transverse foramen fracture, subluxation, or ligamentous injury at any level, or any fracture at the level of C1–C3; (f) near-hanging resulting in cerebral anoxia; or (g) seat belt or other clothesline-type injury with significant cervical pain, swelling, or altered mental status. With the improved accuracy of noninvasive screening modalities, there is a tendency to liberalize screening in an attempt to capture all injuries, rather than restricting screening to groups with the highest risk.^{24–26} Broadened screening guidelines may include combined thoracic and cervical or cranial injuries, but there have not been any large-scale analyses to determine the yield of such protocols.

C. Four-vessel biplanar cerebral arteriography (ART) has been considered the gold standard for diagnosis of BCVI. Unfortunately, it is invasive and resource intensive, and its risks include complications related to catheter insertion (1–2% hematoma; arterial pseudoaneurysm), contrast administration (1–2% renal dysfunction; allergic reaction), and stroke (<1%).¹¹ Duplex ultrasonography is widely used for imaging the extracranial carotid arteries. However, because of its technical limitations and poor sensitivity in clinical trials, there is virtually no role for ultrasonography for BCVI screening.^{3,27} Similarly, with

its documented poor sensitivity and specificity for BCVI,^{12,28} magnetic resonance angiography is not considered a standard screening test for BCVI. In contrast, CT angiography (CTA) has emerged as the preferred screening test for BCVI. Although the accuracy of earlygeneration CTA was poor,12,28 it was improved with multidetector-row (4- and 8-slice) CTA.^{29,30} Sixteen-slice CTA has been adopted by a number of centers and seems to reliably identify clinically significant BCVI.15,26 Three published studies have evaluated the accuracy of 16-slice CTA compared with ART. Eastman et al.14 reported 100% sensitivity of 16-slice CTA for carotid and 96% sensitivity for vertebral artery injuries. Utter et al.29 performed ART on a subset (30%) of their patients with normal CTA and initially found that CTA missed seven BCVI among 82 patients, for a negative predictive value of 92%. However, retrospective review of the CTA images found that the injuries were evident in six of the seven patients, and that the seventh patient's abnormality was most likely not traumatic in origin. Malhotra et al.³¹ have offered a note of caution, reporting 43% false-positive and 9% false-negative rates for CTA. However, as in the series of Utter et al.,29 the inaccuracy of CTA seemed to be related in large part to the radiologists' inexperience, as all of the missed BCVI occurred in the first half of the study period. Thus, it seems that 16-slice (or more) CTA is reliable for screening for clinically significant BCVI, but that the accuracy diminishes with fewer detector rows. If CTA is not available, ART is the gold standard. If ART is not available, it is recommended that an institutional clinical practice guideline be outlined that considers transfer to a trauma center for patients at high risk. In the setting of a symptomatic patient and normal noninvasive screening study, ART is recommended to definitively exclude injury.

- D. A relatively high false-positive rate suggests that CTA may be oversensitive. However, ART may be warranted in the setting of high clinical suspicion and a normal CTA to definitively exclude an injury.
- E. The primary management strategies for BCVI include observation, surgical repair, antithrombotic drugs, and endovascular therapy. In determining the treatment for an individual, the location and grade of the injury (Table 1) as well as symptomatology must all be considered.³² Given the high morbidity and mortality rates historically associated with untreated BCVI, observation should not be chosen unless there are contraindications to alternative

 TABLE 1.
 Blunt Carotid and Vertebral Arterial Injury

 Grading Scale³²

Injury Grade	Description
Ι	Luminal irregularity or dissection with <25% luminal narrowing
II	Dissection or intramural hematoma with ≥25% luminal narrowing, intraluminal thrombus, or raised intimal flap
III	Pseudoaneurysm
IV	Occlusion
V	Transection with free extravasation

strategies. Currently, surgical therapy for BCVI is limited. Grade I injuries are associated with a low enough stroke risk that surgical repair is not justified. Repair is warranted in higher-grade injuries, but surgical access is often precluded by involvement of the carotid artery at the base of the skull.¹¹ Consequently, nonsurgical management is the first-line treatment of BCVI. There are no published prospective randomized studies comparing treatment strategies; management recommendations are made based on retrospective analyses of patients managed per institutional protocols. Early reports recommended systemic anticoagulation with heparin (no bolus; 10 U/kg/h to target partial thromboplastin time 40-50 s), demonstrating improved neurologic outcomes among symptomatic patients and stroke prevention among asymptomatic patients.^{5,11,12} A few retrospective, uncontrolled case series,33-35 as well as more recent large reports from Memphis¹⁹ and Denver³⁶ suggest that systemic heparinization and antiplatelet therapy (clopidogrel 75 mg daily or aspirin 325 mg daily) are equally efficacious in stroke prevention. In the absence of controlled data, systemic heparin may be preferred among patients with neurologic symptoms and in those who have no contraindications. The Memphis data⁵ demonstrate systemic heparinization's clear efficacy in improving neurologic outcomes among symptomatic patients. Furthermore, although statistical significance was not achieved, the large series in Denver¹¹ suggests that heparin may be superior to antiplatelet therapy in stroke prevention (p = 0.07) and in neurologic improvement after ischemic insult (p = 0.15).

- F. Grade V injuries are associated with high mortality and mandate immediate attempts at control. Urgent surgical repair is indicated for accessible lesions, but the majority is inaccessible and require endovascular techniques.^{11,32}
- G. A follow-up imaging study is recommended 7 days to 10 days after injury or for any change in neurologic status. Follow-up imaging led to a change in therapy in 65% of grade I and 51% of grade II injuries and helped plan therapy for grade III injuries.¹¹
- H. In the setting of progressive severe vessel narrowing or pseudoaneurysm enlargement, stents have been deployed in an effort to maintain vascular patency.^{11,32} A review of the Denver experience found a 17% incidence of stent-related complications and 45% occlusion rate, suggesting that risks exceed benefits.³⁷ On the other hand, the Memphis group¹⁹ reported a good safety and patency record. It is clear that controlled trials are needed, caution should be used during stent deployment to avoid dislodging unstable thrombus, and poststent antithrombotic therapy is critical. It is not advisable to deploy stents within the first several days after injury.
- I. It has been recommended that patients receive long-term antithrombotic therapy,^{11,12} but the optimal drug and duration have not been studied. In the absence of documented healing of the vessel, it is reasonable to provide some treatment, as stroke has been reported as long as 14 years after injury. Coumadin was recommended in early series,^{11,12} but with the apparent efficacy of antiplatelet therapy in the early period, it seems that long-term antiplatelet therapy is preferable to warfarin for its safety and

© 2009 Lippincott Williams & Wilkins

cost profile. Aspirin and clopidogrel have different mechanisms of action; in addition, some individuals are resistant to the effects of one or both drugs. Several studies have evaluated the safety and efficacy of dual antiplatelet therapy (aspirin combined with clopidogrel) in a number of clinical situations. Dual therapy is indicated in the setting of acute coronary syndromes and percutaneous coronary interventions, with or without stent placement. On the other hand, it is not recommended in patients who have had a stroke or transient ischemic attack, based on increased bleeding risk and the lack of benefit or increase in mortality.38 More studies are necessary to determine the risk:benefit of dual therapy in BCVI. Lifelong antiplatelet therapy is recommended if the lesion persists. Aspirin is currently the agent of choice, but newer agents with reversible effects may be preferable in the future. Platelet mapping may one day assist in choice of drug and dose.

REFERENCES

- Davis JW, Holbrook TL, Hoyt DB, Mackersie RC, Field TO, Jr., Shackford SR. Blunt carotid artery dissection: incidence, associated injuries, screening, and treatment. *J Trauma*. 1990;30:1514–1517.
- Martin RF, Eldrup-Jorgensen J, Clark DE, Bredenberg CE. Blunt trauma to the carotid arteries. J Vasc Surg. 1991;14:789–795.
- Cogbill TH, Moore EE, Meissner M, et al. The spectrum of blunt injury to the carotid artery: a multicenter perspective. J Trauma. 1994;37:473–479.
- Ramadan F, Rutledge R, Oller D, Howell P, Baker C, Keagy B. Carotid artery trauma: a review of contemporary trauma center experiences. *J Vasc Surg.* 1995;21:46–54.
- Fabian TC, Patton JH, Jr., Croce MA, Minard G, Kudsk KA, Pritchard FE. Blunt carotid injury: importance of early diagnosis and anticoagulant therapy. *Ann Surg.* 1996;223:513–525.
- Parikh AA, Luchette FA, Valente JF, et al. Blunt carotid artery injuries. J Am Coll Surg. 1997;185:80–86.
- Berne JD, Norwood SH, McAuley CE, Vallina VL, Creath RG, McLarty J. The high morbidity of blunt cerebrovascular injury in an unscreened population: more evidence of the need for mandatory screening protocols. J Am Coll Surg. 2001;192:314–321.
- Prall JA, Brega KE, Coldwell DM, Breeze RE. Incidence of unsuspected blunt carotid artery injury. *Neurosurgery*. 1998;42:495–499.
- Biffl WL, Moore EE, Ryu RK, et al. The unrecognized epidemic of blunt carotid arterial injuries: early diagnosis improves neurologic outcome. *Ann Surg.* 1998;228:462–470.
- Kerwin AJ, Bynoe RP, Murray J, et al. Liberalized screening for blunt carotid and vertebral artery injuries is justified. *J Trauma*. 2001;51:308–314.
- Biffl WL, Ray CE, Jr., Moore EE, et al. Treatment-related outcomes from blunt cerebrovascular injuries: the importance of routine follow-up arteriography. *Ann Surg.* 2002;235:699–707.
- Miller PR, Fabian TC, Croce MA, et al. Prospective screening for blunt cerebrovascular injuries: analysis of diagnostic modalities and outcomes. *Ann Surg.* 2002;236:386–395.
- Schneidereit NP, Simons R, Nicolau S, et al. Utility of screening for blunt vascular neck injuries with computed tomographic angiography. *J Trauma*. 2006;60:209–216.
- Eastman AL, Chason DP, Perez CL, McAnulty AL, Minei JP. Computed tomographic angiography for the diagnosis of blunt cervical vascular injury: is it ready for primetime? *J Trauma*. 2006;60:925–929.
- Berne JD, Reuland KS, Villarreal DH, McGovern TM, Rowe SA, Norwood SH. Sixteen-slice multi-detector computed tomographic angiography improves the accuracy of screening for blunt cerebrovascular injury. *J Trauma*. 2006;60:1204–1209.
- 16. Carrillo EH, Osborne DL, Spain DA, Miller FB, Senler SO, Richardson

JD. Blunt carotid artery injuries: difficulties with the diagnosis prior to neurologic event. *J Trauma*. 1999;46:1120–1125.

- Mayberry JC, Brown CV, Mullins RJ, Velmahos GC. Blunt carotid artery injury: the futility of aggressive screening and diagnosis. *Arch* Surg. 2004;139:609–613.
- Spaniolas K, Velmahos GC, Alam HB, de Moya M, Tabbara M, Sailhamer E. Does improved detection of blunt vertebral artery injuries lead to improved outcomes? Analysis of the National Trauma Data Bank. *World J Surg.* 2008;32:2190–2194.
- Edwards NM, Fabian TC, Claridge JA, Timmons SD, Fischer PE, Croce MA. Antithrombotic therapy and endovascular stents are effective treatment for blunt carotid injuries: results from longterm followup. *J Am Coll Surg.* 2007;204:1007–1015.
- Cothren CC, Moore EE, Ray CE, Jr., et al. Screening for blunt cerebrovascular injuries is cost-effective. Am J Surg. 2005;190:845–849.
- Crissey MM, Bernstein EF. Delayed presentation of carotid intimal tear following blunt craniocervical trauma. *Surgery*. 1974;75:543–549.
- Zelenock GB, Kazmers A, Whitehouse WM, Jr., et al. Extracranial internal carotid artery dissections: noniatrogenic traumatic lesions. *Arch Surg.* 1982;117:425–430.
- Biffi WL, Moore EE, Elliott JP, et al. The devastating potential of blunt vertebral arterial injuries. Ann Surg. 2000;231:672–681.
- Biffl WL, Moore EE, Offner PJ, et al. Optimizing screening for blunt cerebrovascular injuries. Am J Surg. 1999;178:517–522.
- Cothren CC, Moore EE, Biffl WL, et al. Cervical spine fracture patterns predictive of blunt vertebral artery injury. *J Trauma*. 2003;55:811–813.
- Biffl WL, Egglin T, Benedetto B, Gibbs F, Cioffi WG. Sixteen-slice computed tomographic angiography is a reliable noninvasive screening test for clinically significant blunt cerebrovascular injuries. *J Trauma*. 2006;60:745–751.
- Mutze S, Rademacher G, Matthes G, Hosten N, Stengel D. Blunt cerebrovascular injury in patients with blunt multiple trauma: diagnostic accuracy of duplex Doppler US and early CT angiography. *Radiology*. 2005;237:884–892.
- Biffl WL, Ray CE, Jr., Moore EE, Mestek M, Johnson JL, Burch JM. Noninvasive diagnosis of blunt cerebrovascular injuries: a preliminary report. *J Trauma*. 2002;53:850–856.
- Utter GH, Hollingworth W, Hallam DK, Jarvik JG, Jurkovich GJ. Sixteen-slice CT angiography in patients with suspected blunt carotid and vertebral artery injuries. J Am Coll Surg. 2006;203:838–848.
- Bub LD, Hollingworth W, Jarvik JG, Hallam DK. Screening for blunt cerebrovascular injury: evaluating the accuracy of multidetector computed tomographic angiography. *J Trauma*. 2005;59:691–697.
- Malhotra AK, Camacho M, Ivatury RR, et al. Computed tomographic angiography for the diagnosis of blunt carotid/vertebral artery injury: a note of caution. *Ann Surg.* 2007;246:632–643.
- Biffl WL, Moore EE, Offner PJ, Brega KE, Franciose RJ, Burch JM. Blunt carotid arterial injuries: implications of a new grading scale. *J Trauma*. 1999;47:845–853.
- Colella JJ, Diamond DL. Blunt carotid artery injury: reassessing the role of anticoagulation. Am Surg. 1996;62:212–217.
- Eachempati SR, Vaslef SN, Sebastian MW, Reed RL, II. Blunt vascular injuries of the head and neck: is heparinization necessary? J Trauma. 1998;45:997–1004.
- Wahl WL, Brandt MM, Thompson BG, Taheri PA, Greenfield LJ. Antiplatelet therapy: an alternative to heparin for blunt carotid injury. *J Trauma*. 2002;52:896–901.
- Cothren CC, Moore EE, Biffl WL, et al. Anticoagulation is the gold standard therapy for blunt carotid injuries to reduce stroke rate. *Arch Surg.* 2004;139:540–546.
- Cothren CC, Moore EE, Ray CE, Jr., et al. Carotid artery stents for blunt cerebrovascular injury: risks exceed benefits. *Arch Surg.* 2005;140:480– 486.
- Hermosillo AJ, Spinler SA. Aspirin, clopidogrel, and warfarin: is the combination appropriate and effective or inappropriate and too dangerous? *Ann Pharmocother*. 2008;42:790–805.

© 2009 Lippincott Williams & Wilkins